



SONO SCAN DIAGNOSTIC CENTRE

The 3D/4D Ultrasound, Colour Doppler Centre & Blood Tests

Dr Preeti Saxena

MBBS, DNB Radio Diagnosis
Consultant Radiologist

SONO SCAN DIAGNOSTIC CENTRE

5-9-1119, Opp. Neeru's Showroom
Beside Agarwal Chamber's
King Koti 'X' Road, Hyd. 500001 (T.S)

CONTACT FOR LAB TEST :

040-2323 4669 / 9290 190 000
9505 355 333 / 9505 135 333

Patient Name	MRS. PREETHI YADAV	Patient Id	260617-049
Age / Gender	41 YEARS / FEMALE	Bill date/ time	17-Jun-2026 /01:41 PM
Referred By	DR. ARCHANA YADAV	Report date/time	17-Jun-2026 /03:34 PM

REAL TIME ULTRASONOGRAPHY OF ABDOMEN AND PELVIS INCLUDING TVS

LIVER: Normal in size and shows homogenous echotexture. No focal or diffuse pathology seen. There is no evidence of intrahepatic biliary dilatation
CBD and portal vein are normal.

GALL BLADDER: Well distended. *Multiple calculi noted. 8 to 10 in numbers.*
Largest measuring 7 mm to 9 mm in size noted in lumen.
Wall thickness is normal. No pericholecystic collection noted.
Detailed evaluation reveals normal calibre of CBD, no obvious calculus in CBD.

SPLEEN: Mildly enlarged in size measuring 13 cm & shows normal parenchymal echotexture. No mass lesions.

PANCREAS: Head, body and tail regions are normal. No evidence of calcifications.
No evidence of peripancreatic fluid collection.
No evidence of mass lesion. Pancreatic duct is normal.

KIDNEYS: Both kidneys are normal in size, shape & echopattern. Collecting system is normal.
Cortico-medullary differentiation is made out. No calculi.
Right kidney : 99 x 34 mm. Left kidney : 91 x 40 mm.

URINARY BLADDER : Well distended. No calculi or masses seen. Wall thickness is normal.

UTERUS: Anteverted; Measures 70 x 34 x 42 mm. Normal in size, shape and echotexture.
Endometrial thickness : 18 mm.
A single pedunculated fundal endometrial polyp measuring 13 x 7 mm is noted.

CERVIX : Bulky with heterogeneous echotexture with single polyp measuring 9 x 9 mm in proximal segment of cervix..

Aadhar Card is Mandatory for all Pregnancy Scans
*Suggested Clinical Correlation if needed please Discuss
3D/4D Ultrasound Technology, Digital X Ray, HSG & 2D Echo
TMT, All Blood Test & ECG available at affordable price
Terms & Conditions of Reporting Mentioned overleaf
Consultant Radiologist



SONO SCAN DIAGNOSTIC CENTRE

The 3D/4D Ultrasound, Colour Doppler Centre & Blood Tests

Dr Preeti Saxena

MBBS, DNB Radio Diagnosis
Consultant Radiologist

SONO SCAN DIAGNOSTIC CENTRE

5-9-1119, Opp. Neeru's Showroom

Beside Agarwal Chamber's

King Koti 'X' Road, Hyderabad, 500001 (T.S)

CONTACT FOR LAB TEST :

040-2323 4669 / 9290 190 000

9505 355 333 / 9505 135 333

Patient Name	MRS. PREETHI YADAV	Patient Id	260617-049
Age / Gender	41 YEARS / FEMALE	Bill date/ time	17-Jun-2026 /01:41 PM
Referred By	DR. ARCHANA YADAV	Report date/time	17-Jun-2026 /03:34 PM

Ovaries : Right ovary measures 40 x 29 x 42 mm. Volume : 26 cc
Left ovary measures 32 x 16 x 31 mm. Volume : 9 cc
Right ovary shows increased ovarian volume.
Increased ovarian - stromal volume ratios.
Antral follicular count of right ovary : 23
Antral follicular count of left ovary : 21.
Multiple small peripherally placed follicles in both ovaries with poor follicular differentiation.

Pelvic adnexa : No adnexal mass lesions noted.

IMPRESSION:

- * **Cholelithiasis.**
- * **Mild splenomegaly .**
- * **Thickened endometrium with single pedunculated fundal endometrial polyp.**
- * **Bulky cervix with cervicitis with single polyp in proximal segment of cervix.**
- * **Bilateral polycystic ovarian disease.**



Suggest clinical correlation.

DR. PREETI SAXENA,

CONSULTANT RADIOLOGIST.

Aadhar Card is Mandatory for all Pregnancy Scans
*Suggested Clinical Correlation if needed please Discuss
3D/4D Ultrasound Technology, Digital X Ray, HSG & 2D Echo
TMT, All Blood Test & ECG available at affordable price
Terms & Conditions of Reporting Mentioned overleaf
Consultant Radiologist



Prof. Dr. Lalith Mohan

M.S. Ortho, MRCS (UK)
Consultant Orthopaedic Surgeon
(Joint Replacement Specialist)
Ex. Prof. of Orthopaedic DCMS
Regd. No. 42651

Dr. Archana

M.B.B.S., D.G.O.,
Fellowship in Infertility
OBS & GYN
Infertility Specialist
Regd. No. 59786

☎: 040-24650429 ☎: 8125033777

PT. Name: Ms. Preeti Yadav Age: 41 yrs Sex: F Date: 3/7/2026

Rx

HTN:

DM:

APD: NO PROD.

ALLERGIES:

Pz L2 / not sterile

Pedunculated fundal sm polyp
for - Hysteroscopic polypectomy.
@ Rainbow Hosp. Heimanathnagar

Rp

continue same Rp



Aehr
surgical profile

~~2D~~ 2D - echo

- Hemoglobin phase
to r/o Abn. Hemoglobin

- Lipid profile

REVIEW :



Prof. Dr. Lalith Mohan

M.S. Ortho., MRCS (UK)
Consultant Orthopaedic Surgeon
(Joint Replacement Specialist)
Ex. Prof. of Orthopaedic DCMS
Regd. No. 42651

Dr. Archana

M.B.B.S., D.G.O.,
Fellowship in Infertility
OBS & GYN
Infertility Specialist
Regd. No. 59786

☎: 040-24650429 ☎: 8125033777

PT. Name : Ms. Preethi Yadav Age: 41 yr Sex: F Date: 19/16/2026

Rx

HTN:

DM:

APD:

ALLERGIES:

LMP - 21/5/2026

Rx

J. Doxycycline 100mg
(G. Doxy ~~MA~~ DR - L)
○ — ○ x 14 days

J. Azithrocl. - 500mg x 7 days
○ — ○

J. Mebtal - spas x 5 days
○ — ○

J. Femilon x 21 days
○ — ○
2000 9.11 (Day 49 M.C.)

J. Tab Ravo 2 - D x 5 days.

REVIEW: ○ — ○

Adv

- Surgical profile

- ECG

Ms Anji Reddy

9154949273



Prof. Dr. Lalith Mohan

M.S. Ortho., MRCS (UK)
Consultant Orthopaedic Surgeon
(Joint Replacement Specialist)
Ex. Prof. of Orthopaedic DCMS
Regd. No. 42651

Dr. Archana

M.B.B.S., D.G.O.,
Fellowship in Infertility
OBS & GYN
Infertility Specialist
Regd. No. 59786

☎: 040-24650429 ☎: 8125033777

PT. Name: Ms. Preeti Yadav Age: 41 yrs Sex: F Date: 3/7/2026

Rx

HTN:

DM:

APD:

ALLERGIES:

None Not Sterilized

Pedunculated fundal sm polyp
for - Hysteroscopic polypectomy.
@ Rainbow Hosp. Heimanagar

Act
surgical profile

~~2D~~ 2D-echo

- Haemoglobin phoresis
to r/o Abn. Haemoglobinopathy

- lipid profile

Rp
continue same Rp

REVIEW :

SONO SCAN DIAGNOSTIC CENTRE

KING KOTL, HYDERABAD

ETH / 218873SUS-26-06-17-35 / 17/06/2026 / Visit No 1



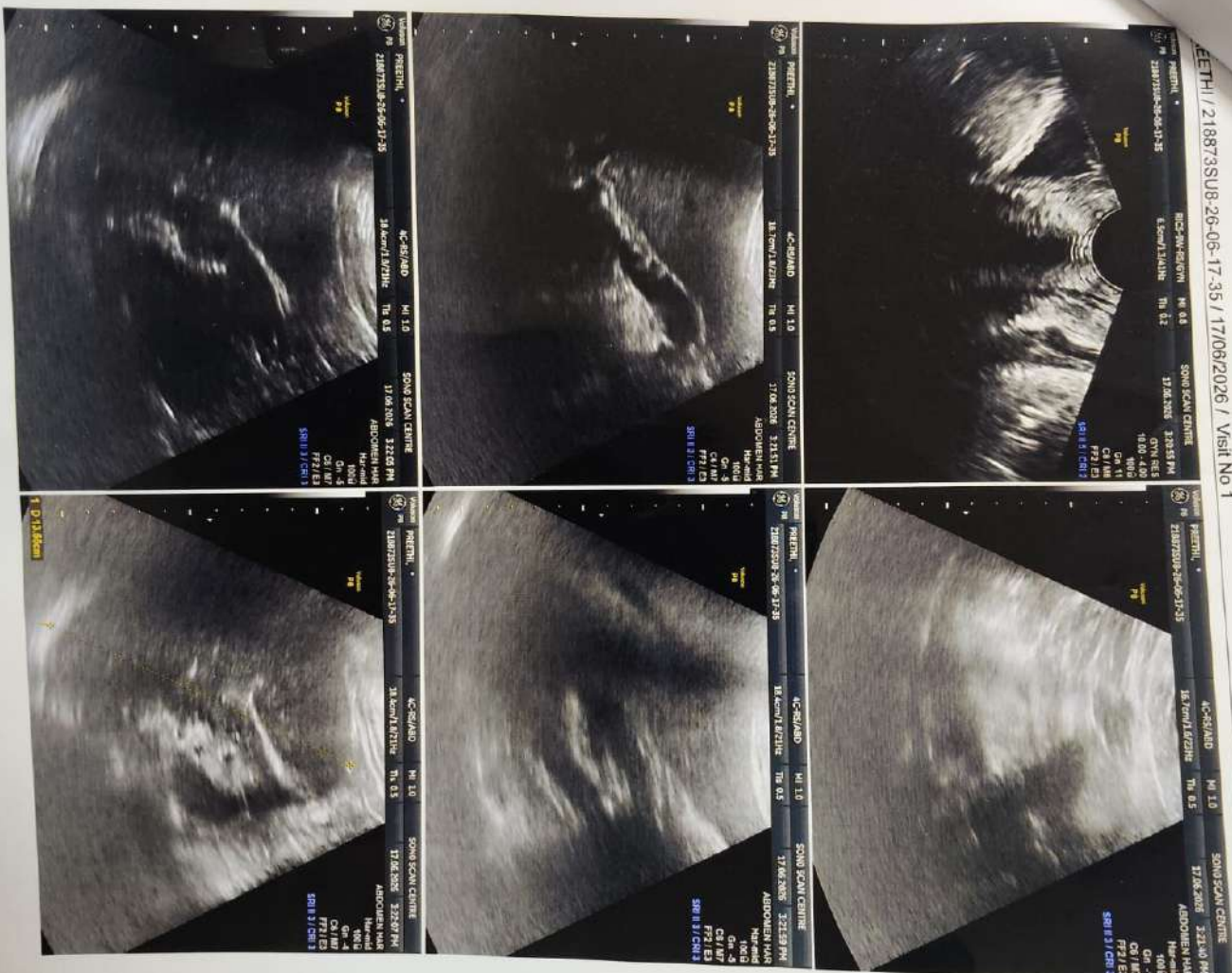

SONO SCAN DIAGNOSTIC CENTRE

KING KOTI, HYDERABAD

PREETHI / 218873SUS-26-06-17-35 / 17/06/2026 / Visit No 1



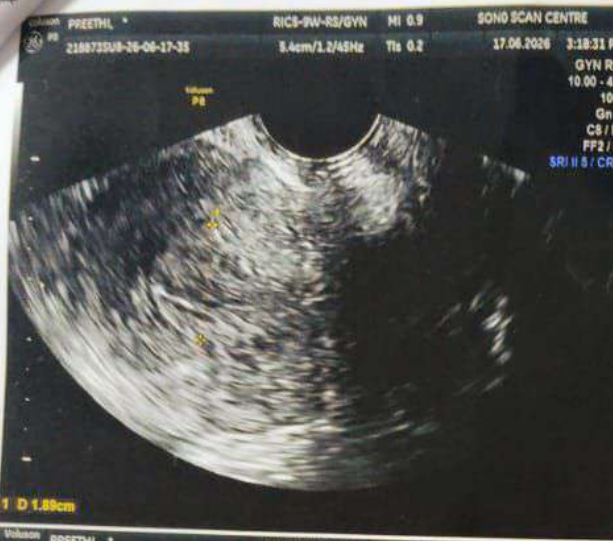

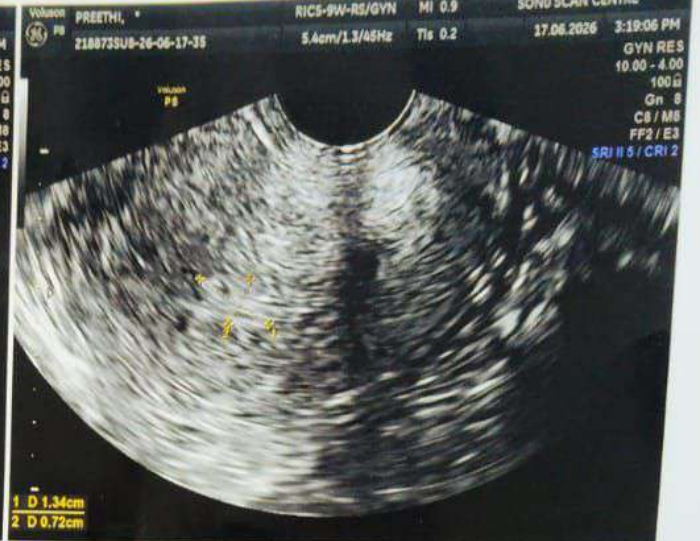

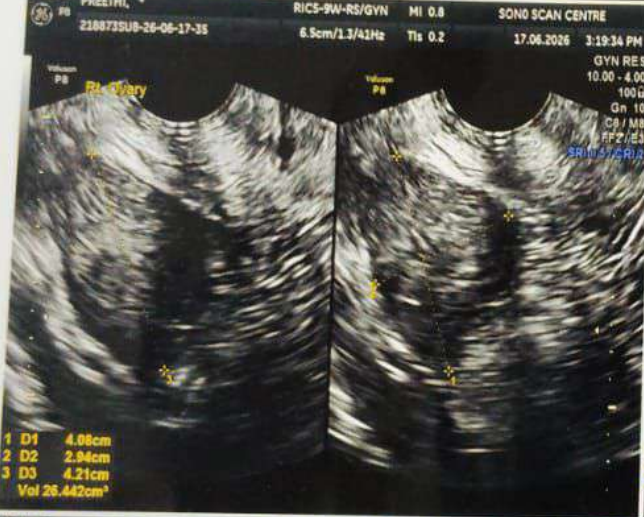

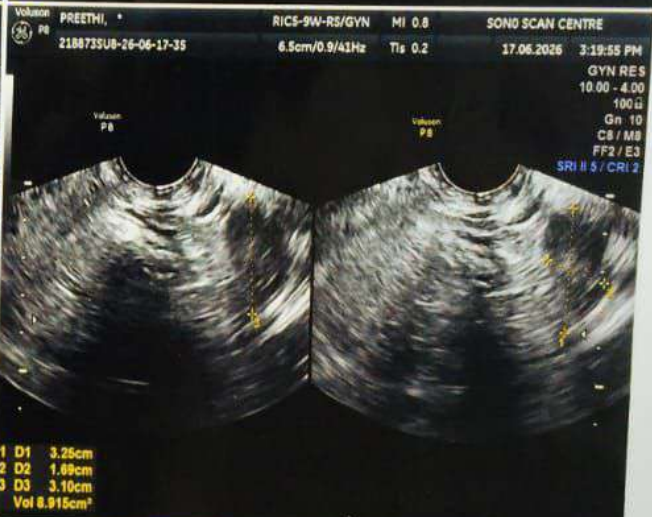

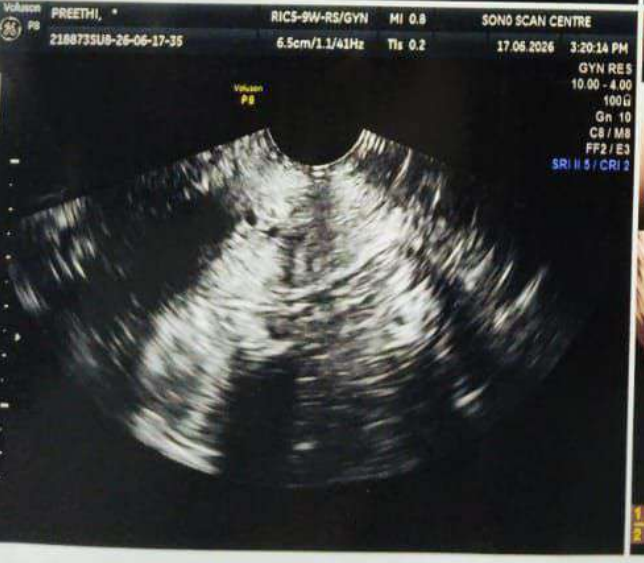

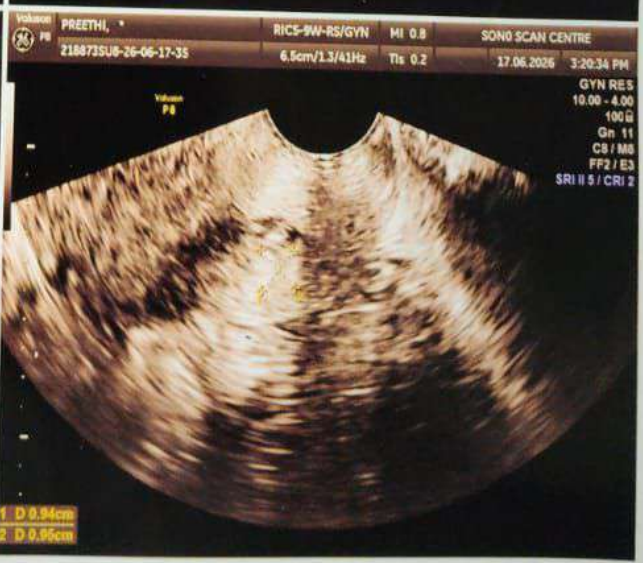

SONO SCAN DIAGNOSTIC CENTRE

KING KOTI, HYDERABAD

PREETHI / 218873SUB-26-06-17-35 / 17/06/2026 / Visit No 1

