

< My E-Card

Health Insurance

**Health Insurance**

Policy No.
OG-27-1501-8403-00000012

Validity
01-APR-26 - 31-MAR-27

Insured Name
ROHINI VARSHA BASKARAN

Age
26

Gender

Health Card Number
GMC-27150130012-5053973



இந்திய அரசாங்கம் Government of India Issue Date: 20/03/2013 ரோஷினி வர்ஷா பாஸ்கரன் Rohini Varsha Baskaran பிறந்த நாள்/DOB: 14/09/1999 பெண் / FEMALE 3745 6603 4171 VID : 9154 3850 0568 6404 எனது ஆதார். எனது அடையாளம்	இந்திய அடையாள அமைப்பு Unique Identification Authority of India Download Date: 18/05/2022 முகவரி: D/O: பாஸ்கரன், 176/117, காந்தி ரோடு, சிரிபெரும்புதூர், காஞ்சிபுரம், தமிழ் நாடு - 602105 Address: D/O: Baskaran, 176/117, GANDHI ROAD, Sriperumbudur, Kancheepuram, Tamil Nadu - 602105 3745 6603 4171 VID : 9154 3850 0568 6404 ☎ 1947 ✉ help@uidai.gov.in 🌐 www.uidai.gov.in
--	---

आयकर विभाग
INCOME TAX DEPARTMENT



भारत सरकार
GOVT. OF INDIA



स्थायी लेखा संख्या कार्ड
Permanent Account Number Card

BLMPB4560N



नाम / Name

ROHINI VARSHA B

पिता का नाम / Father's Name

BASKARAN

जन्म की तारीख / Date of Birth

14/09/1999

हस्ताक्षर / Signature

3D/4D Ultrasound | Colour Doppler | General Sonography
Fetal & Gynaecological Imaging | USG Guided Procedures | Blood Test & Laboratory Services

Patient Name: MRS ROHINI VARSHA BASKARAN	Date: 12/06/2026	DOB: 14-09-1999
Patient Id: 9813	Age/Sex: 26 Years / FEMALE	Mob No. 8870147890
Ref Phy: DR. PADMASHRI PARIMALAM	Address : 10, SUNDAR NAGAR, 4TH AVENUE, EKKADUTHANGAL, CHENNAI 32.	

OBSTETRIC GROWTH AND DOPPLER SCAN

Clinical Details: ML: 1 year, NCM. RMP. Primigravida, spontaneous conception. No DM/HTN, Euthyroid. O positive. Husband: Mr. Ramprasath age 26 years, A positive.

▲AUA:34w0d				▼GA(CorrectedEDD):35w3d CorrectedEDD:14-07-2026			
0510152025303540							
Dating	LMP	GA		EDD			
		Weeks	Days				
By LMP	LMP: 02/10/2025	36	1	09/07/2026			
By Corrected EDD	Corrected LMP: 07/10/2025	35	3	14/07/2026			
By USG	17/10/2025	34	0	24/07/2026			
AGREED DATING IS (BASED ON Corrected EDD)							

There is a single intra uterine gestation in **cephalic** position with spine to maternal **right**.

The fetal cardiac activities and body movements are well seen.

Placenta is **posterior**.

AMNIOTIC FLUID : 12.6 cm AFI is in Normal Range SLP = 5.11 cm

The fetal growth parameters are as follow :

	mm	Weeks	Days	Percentile
Biparietal Diameter :	89.3	36	1	74.4% + + + + +
Head Circumference :	306.5	34	1	3.5% + + + + +
Abdominal Circumference	296.1	33	4	11.6% + + + + +
Femoral Length	62.2	32	2	1% + + + + +
FL/AC = 20.57	HC/AC = 1.04			
FL/BPD = 68.2	BPD/OFD = 85.7%			
Fetal Weight :	2207 Grams +/- 322 Grams.			11% + + + + +
Heart Rate :	148 Beats Per Minute.			

3D/4D Ultrasound | Colour Doppler | General Sonography
Fetal & Gynaecological Imaging | USG Guided Procedures | Blood Test & Laboratory Services

Patient name	Mrs. ROHINI VARSHA BASKARAN	Age/Sex	26 Years / Female
Patient Id	981306124	Visit no	1
Referred by	Dr. Padmashri Parimalam	Visit date	12/06/2026
LMP date	02/10/2025, LMP EDD: 09/07/2026[36W 1D] User EDD: 14/07/2026[35W 3D]		

OB - 2/3 Trimester Scan Report

Indication(s)

Growth & Doppler

Clinical Details: ML: < 1 year, NCM. RMP. Primigravida, spontaneous conception. No DM/HTN, Euthyroid. O positive. Husband: Mr. Ramprasath age 26 years, A positive

Real time B-mode ultrasonography of gravid uterus done.

Route: Transabdominal

Single intrauterine gestation

Right Uterine	0.45	

Left Uterine	0.48	
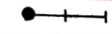

Mean PI	0.465	

Fetus
Survey

Presentation - Cephalic
spine right.

Placenta - Posterior

Liquor - Normal

Amniotic fluid index = 12.57

Umbilical cord - single loop of cord around the neck.

Fetal activity present

Cardiac activity present

Fetal heart rate - 148 bpm

Biometry

BPD 89.3 mm 36W (69%ile) 	 HC 306.5 mm 34W 1D (5%ile) 	 AC 296.1 mm 33W 4D (18%ile) 	 FL-Rt 62.2 mm 32W 2D (5%ile) 	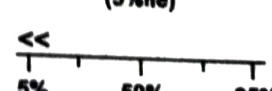 EFW BPD,HC,AC,FL 2207 grams (16%ile) 

--	---	--	--	---

Patient name	Mrs. ROHINI VARSHA BASKARAN	Age/Sex	26 Years / F
Patient Id	981306124	Visit no	1
Referred by	Dr. Padmashri Parimalam	Visit date	12/06/2026
LMP date	02/10/2025, LMP EDD: 09/07/2026[36W 1D] User EDD: 14/07/2026[35W 3D]		

Fetal doppler

Middle Cerebral Artery PI	1.57	● (24%)
Umbilical Artery PI	0.9	● (46%)
Ductus Venosus PI	0.66	● (56%)
Cerebroplacental ratio	1.744	● (13%)
MCA PSV MOM	PSV : 55.41 MOM : 1.06	

Impression

Single intrauterine gestation corresponding to a gestational age of 35 Weeks 3 Days

Menstrual age 36 Weeks 1 Day

cEDD 14/07/2026

Placenta - Posterior

Presentation - Cephalic

Liquor - Normal

Estimated fetal weight according to BPD,HC,AC,FL :- 2207 + / - 220.7 gms.

- HC & FL are at 5th centile.

- EFW is at 16th centile.

for *Ujagameeralashi*
DR. INTHULAN THIRAVIARAJ MBBS MDRD DNB FRCR
CONSULTANT RADIOLOGIST



IP ADMISSION SHEET FOR OBSTETRICS

Presenting Complaints

- * Patient c/o leaking PV since 34m
- * Able to perceive fetal movements well
- * No lower Abdominal Pain.

Obstetric Formula:

Primu

Obstetric History:

G₁ - PP, Spontaneous conception

Present Pregnancy Record:

Booked and Immunised

NT Scan - Normal; FTS - Low risk,

Anomaly Scan - Normal

RISK FACTORS:

PROM (Since 3A 28/6)

Height: cm

Weight: 50.5 kg

Allergies: Nil

Breast: ☒ Normal ☐ Abnormal

General Examination:

Consciousness: Conscious Pallor: No

Icterus: No Edema: No

Temp: Normal PR: 88/min

BP: 110/70 mmHg DTR:

CVS: S2 ⊕ RS B/L NUBS ⊕

Liver/Spleen: Urine Output:

LMP: 2/10/2025

EDD:

Corrected EDD: 14/07/2026

GA:

Menstrual History: Regular: ☒ Yes ☐ No

Obstetric Examination

M/S - 1yr, NCM

Fundal Height: Term

Ut. Activity: ☒ Relaxed ☐ Mild ☐ Mod ☐ Severe

Liquor: ☒ Adequate ☐ Oligo ☐ Poly

PP: ☒ Cephalic ☐ Breech Others _____

Head Fifts Palpable: 4/5th

FHS: ☒ Normal ☐ Tachy ☐ Brady ☐ Absent

Per Speculum Examination

Draining: ☐ Present ☐ Absent ☐ Bleeding

Colour of Liquor: ☐ Clear ☐ Meconium ☐ Blood Stained

Vaginal Examination

Cervix: ☒ Long ☐ Partially effaced ☐ Effaced

Os: Closed Dilated os admits 1 finger tight

Membranes: ☐ Present ☒ Absent

Liquor: ☒ Clear ☐ Meconium ☐ Blood Stained

Presenting Part: ☒ Vertex ☐ Breech ☐ Others

Sutton: ☒ -3 ☐ -2 ☐ -1 ☐ 0 ☐ +1 ☐ +2

Pelvis: ☒ Adequate ☐ Doubtful

DIAGNOSIS

Primu

LMP - 02/10/2025

GA - 37 weeks + 5 days

M/S - 1yr

C. EDD - 14/07/2026

PROM

NCM

RMP

O +ve



Family History: Father - HTN	Surgical History: H/o Lacer for Renal <u>calculus</u> procedure. H/o Fracture in (D) foot (Hairline #)
Medical History: Nil	Medication History: Nil
Plan of Care: <u>CIIT Dr. Padmasree</u> - 1. Misoprostol 200mcg sublingual - check for contractions after 2 hours. - Inj SUPACEF 1.5g IV 10-1 (AM)	Investigations: CTG - Reactive

Doctor Name: Dr. Parithra / Dr. Shreedevi

Signature: Dr. 2217

Date & Time: 28/06/2026 3:30 AM

Consultant Name: Dr. Padmasree

Signature: Dr. 2217

Date & Time: 28/06/2026 3:30 AM